auditory nerve
cochlea
ear canal
ossicles
eardrum
semicircular canals
pinna
eustacian tube



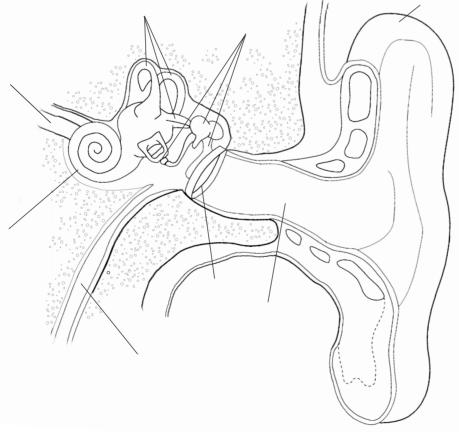

auditory nerve
cochlea
ear canal
ossicles
eardrum
semicircular canals
pinna
eustacian tube